# SEVERE HIV-1 ENCEPHALITIS AND DEVELOPMENT OF CEREBRAL NON-HODGKIN LYMPHOMA IN A PATIENT WITH PERSISTENT STRONG HIV-1 REPLICATION IN THE BRAIN DESPITE POTENT HAART

# CASE REPORT AND REVIEW OF THE LITERATURE

M. Baeuerle<sup>1</sup>, M. Schmitt-Haendle<sup>1</sup>, A. Taubald<sup>1</sup>, S. Mueller<sup>1</sup>, H. Walter<sup>2</sup>, C. Pfeiffer<sup>1</sup>, B. Manger<sup>1</sup>, T. Harrer<sup>1</sup>

> <sup>1</sup>Department of Medicine III, University of Erlangen-Nuremberg, Germany <sup>2</sup>Institute of Clinical and Molecular Virology, German National Reference Centre for Retroviruses, University of Erlangen-Nuremberg, Erlangen, Germany

Abstract: A 39 year old patient with HIV-1 infection, who was asymptomatic without antiretroviral therapy (HAART) for ten years, developed severe encephalopathy. Despite therapy with a four drug antiretroviral combination regimen including two protease-inhibitors (PI), plasma viral load could not be suppressed sufficiently with persistence of low level viremia of 3.08-3.40 log copies/ml, even after addition of two other antiretroviral drugs. On therapy the patient showed improvement of clinical symptoms, however with severe persisting cognitive deficits. Repeated parallel measurements of viral load showed a far higher viremia in the cerebrospinal fluid than in the plasma. Resistance testing provided no evidence of relevant PI-mutations and analysis of protease inhibitor levels demonstrated good plasma levels. 17 months after start of HAART, the patient developed a cerebral Non-Hodgkin lymphoma, leading to his death despite radiation therapy. There has been a dramatic reduction in the prevalence of HIV-1 associated CNS events in the post-HAART era. Nevertheless, subgroups of patients are infected with neurotropic viral variants which could cause progressive neurological pathology as they can not be reached sufficiently by the available drugs. These patients require the development of new drugs that achieve a better penetration into the brain.

*Key words:* HIV-1 encephalitis, Non-Hodgkin lymphoma, HIV-1 replication, HAART

### INTRODUCTION

Antiretroviral combination treatment has profoundly reduced morbidity and mortality in HIV-1 infection. In the vast majority of antiretroviral-naive HIV-1-infected patients introduced to combination therapy, HIV-1 is rapidly cleared in the plasma [1] and CD4+ cell counts increase. However, despite the potent suppression of plasma viral load and the immune reconstitution on HAART, there have been concerns that insufficient penetration of antiretroviral drugs into the brain could allow persistent HIV-1 replication in the central nervous system (CNS) leading to a progressive encephalopathy in a growing number of patients [2-4]. HIV-1 can be detected in the cerebrospinal fluid (CSF) [5] as well as in brain tissue [6]. In about 20-50% of HIV-infected patients, the disease causes neurological impairment, and dementia develops in up to 66% of patients with AIDS [7]. In the CNS, virus is present during all stages of HIV infection [8-12] and the level of HIV-1 RNA within the CSF has been shown previously to correlate with neurological impairment [8, 10, 13-15]. Fortunately, so far, most studies showed in the majority of patient efficient suppression of HIV-1 viremia in the CSF and improvement of neurological symptoms due to HAART [16-23]. Nevertheless, due to the infection of long-living cells infected cells may persist in the CNS despite the high potency of HAART [24-28].

In this report, we describe an HIV-1 infected patient suffering from severe encephalitis associated with persistent high-level HIV-1 replication in the brain despite therapy with a potent HAART regimen.

## CASE PRESENTATION

We report on a 39 year old homosexual male patient who was diagnosed with HIV-1 infection in 03/1990. He refused antiretroviral therapy for personal reasons, despite a continuous decrease of the CD4+ T-cell count to below  $50/\mu$ l. Except for disseminated warts he was asymptomatic until 11/2000 when he developed a severe encephalopathy with confusion, impairment of short-term-memory, disorientation and crying fits. MRI of the brain revealed a massive diffuse leukencephalopathy (Fig. 1). PCR analysis of CSF yielded negative results for CMV, EBV and JC-Virus. His CD4+ count had dropped from  $87/\mu$ l in 1996 to  $9/\mu$ l and he showed a high viral load of 5.74 log copies/ml. Start of HAART with lopinavir/r, nevirapine, stavudine and lamivudine achieved a partial clinical improvement, but the patient still suffered from severe cognitive deficits. Despite addition of ritonavir boosted saquinavir, which was later exchanged by amprenavir and tenofovir, the viral load could not be suppressed below the detection limit of 50 copies/ml during the following year, but

persisted at low levels of 2.74 to 3.4 log copies/ml. The CD4+ T-cell count rose to a maximum value of  $203/\mu l$ in 04/2002. Repeated parallel measurements showed a high viral load of up to 4.86 log copies/ml in the CSF whereas plasma viral load remained stable between 3.08 and 3.4 log copies/ml. Genotypic resistance assays performed from liquor and plasma for Reverse Transcriptase (RT) and Protease in 02/2002 were identical except an amino acid variation at position 182 and 268. Both sequences showed only the I178M substitution as significant RT mutation, in addition to the mutations R211K and L214F. No PI associated mutations were found within plasma and CSF viruses. PCR analysis of CSF in 11/2001 for other viruses yielded a positive result for HHV8 and EBV and negative results for JC-Virus and CMV. Despite several modifications of the HAART regimen and additionaly intravenous treatment with foscarnet, that is supposed to reach good CSF levels, the viral load in the CSF could not be suppressed. Analysis of levels of the protease inhibitors demonstrated good plasma levels for lopinavir, saquinavir and amprenavir. In 04/2002, after 17 months of HAART, the patient was hospitalized with a seizure. MRI revealed a mass in the left frontal lobe of the brain (Fig. 2). Stereotactic biopsy evidenced a high grade diffuse large-cell Lymphoma with positive detection of EBVand HHV8- DNA within the tumor-tissue. Radiation therapy was delayed by the patient for personal reasons and the patient died 06/2002 from progressive lymphoma one month after irradiation was begun (Fig. 3).

#### DISCUSSION

Despite a potent antiretroviral 7-drug combination regimen, plasma viral load could not be fully suppressed in this patient. There was no evidence of a poor compliance of the patient, as measured serum drug levels were always in the active range and medication was well tolerated by the patient. In addition, during hospitalisation intake of drugs was monitored. Genotypic resistance analysis showed only the three RT-mutations I178M, R211K and L214F, but no mutation associated with resistance against protease inhibitors or against nevirapine. Thus, the insufficient suppression of plasma viral load could not be explained alone by drug resistance. Analysis of CSF fluid revealed high HIV-1 RNA levels, demonstrating ongoing excessive HIV replication in the brain. Sequence analysis of CSF derived virus revealed the identical pattern of drug resistance mutations as in the plasma. In consideration of this, we assume that the persistent low levels of HIV-1 in the peripheral blood were derived from the ongoing replicating HIV-1 pool in the CSF. There are controversial reports about the correlation between plasma and CSF HIV-1 RNA concentrations. Some studies found no correlation between the plasma and the CSF viral burden [14, 17, 29, 30], whereas in other reports this correlation was observed [10, 26, 31-34], mostly depending on HIV stage and the presence of neurological disease. For example, Antinori et al. [26] showed a significant linear correlation between CSF and plasma viral load in HAART-experienced, but not in drug-naïve subjects.

Still, little data exist about the nature of viral infection and viral replication in the different compartments of the CNS. HIV-1 enters the CNS early in the course of infection [5, 6, 35] and the CNS can remain a viral reservoir for years [36]. HIV antigens and/or genome have been detected in the brains of HIV-infected patients in all stages of infection [37-39]. Systemic infection of the lymph system and blood does not seem to be the direct source of CSF HIV-1. HIV-1 is believed to enter the CNS in different ways, either as free virus [40] or via infected immune cells, crossing the blood-brain barrier and/or the CSF-brain barrier. Recent evidence suggests penetration of brain microvascular endothelial cells (BMVECs) by cell-free virus through macropinocytosis (mitogen-activated protein-kinase dependent) [41]. BMVECs exposed to HIV-1 up-regulate expression of the intercellular adhesion molecule ICAM-1, which in turn may facilitate leukocyte migration across the blood-brain barrier and increase the access of both cell-free virus and infected cells to the CNS [41]. In addition, tumor-necrosis factor-alpha (TNF- $\alpha$ ) secreted by infected macrophages [42], increase bloodbrain barrier permeability by activation of guanylate cyclase and tyrosine kinase [43]. Apart from CD4+ Tlymphocytes, which are the major targets for infection with HIV-1, cells of the mononuclear phagocyte system play a critical role in the brain, too, both as host cells and as potential reservoir for HIV-1 in vivo. The most accepted model for entry of HIV-1 to the CNS, known as "Trojan horse" hypothesis [44], describes infiltration by infected monocytes that later differentiate into macrophages [45]. This kind of viral transport into the brain has also been described for feline immunodeficiency virus (FIV), simian immunodeficiency virus (SIV), and human T-cell leukaemia virus type I (HTLV-I), and it may therefore be a common mechanism for retroviral and lentiviral penetration of the brain [44, 46, 47]. Furthermore, the choroid plexus, the vascularized structure that makes up the boundary between circulating blood and CSF, seems to have a potent role in spreading the virus. HIV-1 strains derived from the choroid plexus are related to strains isolated from both the brain parenchyma and the periphery [48] and a recent study using the FIV model demonstrated productive infection of the choroid plexus [49]. The origin of CSF HIV-1 RNA is still controversial, whether it derives from endogenous viral production in the CNS, or originates from systemic sources, and is still a matter of investigation. A model including two prototypes of CNS infection by HIV-1 has been proposed: 1. a shortlived, transitory infection in the early stages of the disease, sustained by trafficking across the blood-brain barrier of infected CD4+ cells, rapidly renewed by the bloodstream; 2. a predominantly autonomous CSF infection in the late stages, sustained by long-living cells in the CNS [30, 50]. Subsequent conclusion is the need of blood-brain barrier penetrating drugs in advanced stages of infection with associated neurological disease, while in early stages CSF response to therapy may not necessarily require high-level CSF drug concentrations.

HIV infection is mediated by CD4 as the principal receptor on lymphocytes and macrophages. However, CD4 expression is comparatively low in the brain although brain derived strains of HIV utilize CD4 for infection. Several co-receptors have been reported to exist such as CCR5 on macrophages and CXCR4 on lym-

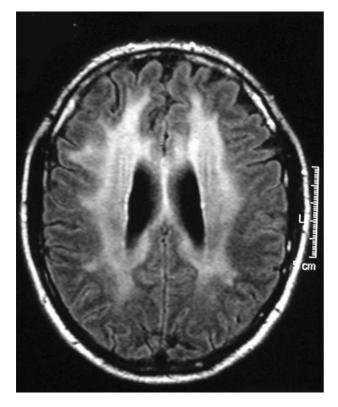

Fig. 1. MRI of the brain, showing massive diffuse white matter hyperintensities as a sign of HIV associated encephalophathy.

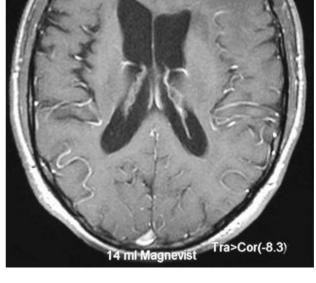

AH

Fig. 2. MRI of the brain, showing a tumor with surrounding edema in the left frontal lobe, revealed as high grade diffuse large-cell Lymphoma.

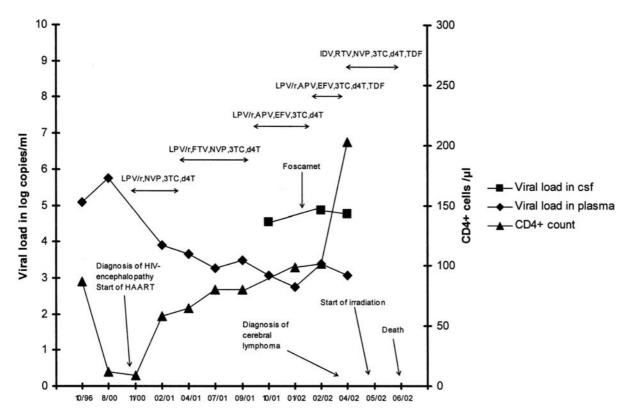

Fig. 3. CD4+ cell count, HIV-1 viral load and selected medication from 1996 to 2002

phocytes. CCR5, the chemokine receptor for RANTES, macrophage inflammatory protein (MIP)-1- $\alpha$  and MIP-1- $\beta$ , is the primary co-receptor used by most HIV iso-

lates recovered from the CNS, whereas CXCR4 is used by isolates from the periphery [51-54]. Because cells of the macrophage lineage are the only known cells in the CNS that express both CD4 and CCR5, they seem to be the only productively infected cells within the brain [55]. In contrast, Gorry et al. [56] showed that CXCR4 can mediate efficient virus entry into microglia and suggest that CXCR4 usage in brain may be more prevalent than commonly thought. Moreover, an association between the abilities of primary viruses to replicate in macrophages and microglia is irrespective of co-receptor usage. These findings suggest that M-tropism rather than CCR5 usage predicts HIV-1 neurotropism. However, in patients with severe HIV-1 related neuropathy, astrocytes (expressing CXCR4) and neurons may also become infected [57]. There is evidence suggesting that genetic heterogeneity in HIV-1 may play a role in the infection of brain tissue. The genetic evolution of HIV-1 within the brain is distinct from that in lymphoid tissues and other organs due to the variety of adaptive pressure in different compartments (e.g., different resident cell types, immunologic characteristics and drug concentrations) and viruses infecting the CNS differ from strains prevalent in the systemic circulation [36, 58-64]. The hypervariable V3 of HIV gp120 derived from brain has been shown to be critical for HIV infection of macrophages and microglia [65, 66]. It has been demonstrated that brain-derived HIV-1 V3 sequences mediate the use of CCR5 and CCR3, but not CXCR4 as co-receptors [67]. Repeated passages of HIV in vitro can result in mutations in the envelope that resemble mutations identified in brain-derived sequences, suggesting that the virus may adapt to the brain [68].

HIV-1 can be isolated from the CSF of more than 50% of individuals early in the course of disease, infection of the CNS occurs in only about 20%, despite the preponderance of macrophagetropic strains, most of which can replicate in microglia [68].

As well as the entry of HIV-1 into the CNS, the mechanisms responsible for the development and progression of HIV related neuropathy remain poorly understood. Many studies indicate that viral replication in blood is extremely high in persons with HIV-1 infection and the balance established between viral replication and clearance shown in the viral load set point is predictive of the course of systemic disease [1]. Conflicting results have been found in the correlation between plasma and CSF viral load. In many studies a positive correlation has been noted [10, 31, 69], but in others no correlation was found [14, 29, 70, 71]. Different study populations and the influence of antiretroviral therapy may explain these differences. Interestingly, despite a 1000-fold higher concentration of monocytic cells in the blood, the plasma viral load exceeds the CSF viral load by only 5-10 times and in fact, more than 20% of patients without antiretroviral therapy have higher HIV-1 RNA levels in CSF than in plasma [72]. However, the role of viral load in brain in relation to the development of neurological disease is less clear. In patients with HIV-1 encephalitis, the level of CSF HIV-1 RNA has been correlated with the degree of cognitive impairment [10, 14, 29, 73] and, on the contrary, HIV-1 RNA levels of neurologically asymptomatic patients are usually lower in the CSF than in plasma [9, 32]. In contrast, studies of brain-derived viral mRNA and proviral DNA in brain tissue indicate no significant difference in levels between AIDS patients

with and without HIV dementia [74, 75], while viral load in the brain measured by immunostaining or quantitative molecular methods is closely associated with the extent of pathological change accompanying HIV encephalitis [76].

In literature, most studies describe an effective suppression of CSF viral load in the bigger part of patients, parallel to suppression of plasma viremia after administration of antiretroviral therapy with two reverse transcriptase inhibitors or HAART [17, 18, 26, 77]. But different response dynamics between the two compartments CSF and plasma, with slower response in the CSF, have been observed [30, 50, 78], as well as a greater variability between patients in the CSF viral loads than in the plasma viral loads [79]. Even a more pronounced antiretroviral effect in CSF than in blood in some patients was found [80]. Various reasons for slower elimination of viral RNA from the CNS are supposable, like insufficient drug levels, emergence of drug resistance, or different patterns of HIV replication in the CNS. But predicting the response to HAART in the CSF seems not only to depend on viral factors or drug penetration through the blood brain barrier. Data from Eggers et al. [4] indicate that slow virus elimination from the CSF and a high extent of compartmental discordance of viral decay kinetics between plasma and CSF is associated with the presence and the severity of symptomatic CNS involvement. This seems not to be associated with low levels of antiretroviral drugs in the CSF or plasma, or with viral drug resistance, and consistent to the case we describe, an increasing CSF viral load during HAART was found in some patients. Also other groups report on "CNS escape", e.g. patients with neurological symptoms and high CSF HIV-1 RNA levels despite HAART and undetectable plasma viral loads [78, 81]. These observations are endorsed by the data demonstrating persistent immunoactivation in the CSF despite effective antiretroviral therapy, suggesting a remaining low viral replication within the brain parenchyma that cannot be detected with CSF HIV-1 RNA measurement [82]. The CSF levels of neopterin and beta-2-microglobulin, surrogate markers of intrathecal immunoactivation, have been found to be predictive markers of HIV-1 associated dementia (Brew et al. 1996). Whether the CSF viral load and intrathecal immunoactivation correlate during long-term antiretroviral treatment is not yet known.

The CNS is considered to be a distinct pharmacological compartment. The blood-brain barrier restricts the passage of antiretroviral drugs [84] and antiretroviral drugs differ largely in their ability to penetrate the blood-CSF barrier [85]. The therapeutic efficacy of HAART in the CNS is dependent at least in part on its ability to achieve inhibitory concentrations. Among the different classes of available drugs, protease inhibitors (PI) appear to have the lowest CSF levels. The nucleoside reverse transcriptase inhibitors (NRTI) zidovudine, stavudine, lamivudine and abacavir, but not didanosine or zalcitabine, penetrate fairly well into the CSF, where concentrations above the median inhibitory concentration (IC50) levels are reached [17, 86-89]. Also, the non nucleoside reverse transcriptase inhibitors (NNRTI) efavirenz and nevirapine penetrate into the CSF in sufficient concentrations [90]. CSF levels above the IC50 were reached by the PI indinavir, but not by ritonavir, saquinavir, or nelfinavir [91, 92]. The major problem evolving from insufficient CNS drug penetration is the potential harbouring of genotypically different viruses in the CNS with the potential to reseed into the blood plasma. Lanier and colleagues [93] noted that 14 of 21 baseline pair samples (67%) had different CSF and blood plasma genotypes in patients who were randomized to stable background therapy with or without abacavir. Venturi et al. [94] obtained paired CSF and plasma samples from 21 HIV-infected patients, 14 receiving ART and 7 ART naive. Patterns of resistance in both compartments were different in several individuals. Cunningham et al. [95] showed that 10 of 31 patients with a variety of neurological disorders demonstrated clear differences in resistance patterns between their CSF and blood compartments, with a higher occurrence of AIDS dementia complex diagnosis in the discordant resistance profile group compared with that of the patients with identical resistance profiles. In our case, the same pattern of mutations was found in CSF and plasma, with no evidence for significant resistance against the administered antiretroviral therapy. This, and results of other groups, showing fewer exhibitions of mutations in brain-derived viruses associated with drug-resistance than matched blood-derived HIV isolates [36, 96], does not support the credence to "compartmentalization" of drug resistant variants, reflecting poor CNS drug penetration and/or limited replication in the brain.

In the case we describe, the patient developed clinical signs of a severe HIV associated encephalopathy with distinct cognitive deficits and generalized white matter lesion in the MRI. A slight clinical improvement was observed after starting HAART, but repeated MRI showed no significant reduction of the leukencephalopathy. The pathogenesis remains unclear: a direct injury of white matter by HIV-1 is likely, e.g. by damaging oligodendrocytes or brain endothelial cells or by directly injuring myelin. Viral proteins, including the envelope glycoprotein gp160, which is cleaved into gp120 and gp41, and the HIV transactivator protein, Tat, have the potential for neurotoxicity [97-99]. Gp120 has shown to be directly and indirectly neurotoxic in vivo and in vitro [100-102]. At low concentrations, gp120 has been demonstrated to damage cultured neurons by inducting apoptosis mediated by p38 mitogen activated protein kinase [99, 103] or through the activation of JNK and ERK pathways [104]. Specific domains within gp120 have been implicated as especially neuropathogenic, including CD4-binding [105] and the V3 regions [106]. It has also been shown that gp120 affects intracellular signalling that controls the expression of different cell adhesion molecules, cytokines, and perhaps nitric oxide through the JAK-STAT pathway [107]. Other proteins, including Tat, gp41 and Nef have been shown to be neurotoxic in vitro [97, 108]. Tat is also secreted by infected cells and may induce neuronal death through apoptosis directly via increases of intracellular calcium, or indirectly, by stimulating macrophages to produce matrix metalloproteinases that induce neuronal apoptosis and whose expression is upregulated in the brains of patients with HIV associated dementia [98]. Other results suggest that Tat toxicity is

dependent upon a polyamine sensitive site on the Nmethyl-D-aspartate receptor [109]. Additionally, Conant and colleagues [110] have shown that Tat induces the expression of MCP-1 in astrocytes, which may influence macrophage trafficking in the CNS while other data reports increased production of neurotoxic quinolinic acid, a glutamate receptor agonist, by both Tat and Nef [111]. The neurotoxicity of HIV-1 is closely associated with the ability to induce fusion in monocyte derived macrophages, which may result from the increased affinity for CCR5. The immune system can injure white matter by several mechanisms, including the release of pro-inflammatory cytokines like tumornecrosis-factor-alpha (TNF- $\alpha$ ), interleukin-1 (IL-1), interleukin-6 (IL-6) and tissue growth factor-beta (TGF- $\beta$  [112-115]. Although most cells in the CNS can produce cytokines, the chief sources are activated glial cells that include macrophages, microglia and astrocytes. TNF- $\alpha$  is an inflammatory cytokine that has received extensive attention for its potential neurotoxic effects and ability to influence the release of other cytokines. TNF- $\alpha$  is released by micoglia and astrocytes [113, 116] in HIV infection and may be directly toxic to neurons [117]. It has been showed, that TNF- $\alpha$  mRNA and protein levels are increased in the brains of patients with HIV dementia compared to patients without dementia or uninfected controls, furthermore, the level was correlated with the severity of dementia [115].

As mentioned in the introduction, there seems to be an increasing incidence of HIV-associated leukencephalopathy [27, 28] in patients who failed antiretroviral therapy. Prior to the era of HAART, most reports described leukencephalopathy cases that were either associated with opportunistic pathogens, such as ICV, CMV or EBV, or did not specifically exclude them [118-121]. But in the cases described in recent literature, myelinotoxic viruses were not detected, so leukencephalopathy more probably results from HIV, the immune system, or antiretroviral drugs (e.g., certain NRTI, such as stavudine, can inhibit mitochondrial DNA polymerase, resulting in mitochondrial injury and impaired cell metabolism). In the case we describe, analyses of the CSF and the additional brain biopsy yielded positive PCR results for HHV8 and EBV. In addition to their potential myelinotoxic effects, we assume that the inadequate control of these two oncogenic herpes viruses due to HIV-1 associated immunosuppression was an important factor in the development of the cerebral Non-Hodgkin lymphoma.

Most HIV-1 infected patients benefit from antiretroviral therapy and studies investigating viral suppression in the CSF during HAART demonstrate decreasing CSF viral load together with effective suppression of plasma viremia [17, 18, 77]. However, at least in a subgroup of patients on HAART, residual HIV-1 replication in the brain may cause disease and, consequently, the ongoing replication may constitute a major and independent source of HIV-1 RNA, particularly for late stages of the disease [50] and may contribute to systemic failure to HAART [33, 78]. It is important to be aware of the potential risk of continued HIV-1 replication in the brain despite otherwise effective antiretroviral therapy and the menace of subsequent reseeding of virus into the blood plasma, as presumed in the pre-

July 29, 2005

sented case. These patients require eradication of HIV-1 from these reservoirs may not currently be feasible but a strategy needs to be implemented to identify possible combinations of antiretroviral drugs that can suppress viral replication to the lowest possible concentrations at all sites. That points up the importance of CSF HIV-1 RNA examination in patients with persistent neurological symptoms on HAART. Such patients need more potent antiretroviral drugs with a better CNS penetration than current available drugs.

Acknowledgment: With support of the DFG (SFB 466, project B6, T. Harrer) and the German Competence Network HIV/AIDS (T. Harrer, H. Walter).

#### References

- Perelson, A. S., et al. (1997). "Decay characteristics of HIV-1infected compartments during combination therapy." Nature 387(6629): 188-91.
- Dore, G. J., et al. (1999). "Changes to AIDS dementia complex in the era of highly active antiretroviral therapy." Aids 13(10): 1249-53.
- Dore, G. J., et al. (2002). "Impact of highly active antiretroviral therapy on individual AIDS-defining illness incidence and survival in Australia." J Acquir Immune Defic Syndr 29(4): 388-95.
- Eggers, C., et al. (2003). "Delayed central nervous system virus suppression during highly active antiretroviral therapy is associated with HIV encephalopathy, but not with viral drug resistance or poor central nervous system drug penetration." Aids 17(13): 1897-906.
- Schacker, T., et al. (1996). "Clinical and epidemiologic features of primary HIV infection." Ann Intern Med 125(4): 257-64.
- Davis, L. E., et al. (1992). "Early viral brain invasion in iatrogenic human immunodeficiency virus infection." Neurology 42(9): 1736-9.
- Janssen, R. S. (1997). Epidemiology and neuroepidemiology of human immunodeficiency virus infection. AIDS and the nervous system. L. R. Berger JR. Philadelphia, Lipincott-Raven. 21.
- Ellis, R. J., et al. (1997). "Cerebrospinal fluid human immunodeficiency virus type 1 RNA levels are elevated in neurocognitively impaired individuals with acquired immunodeficiency syndrome. HIV Neurobehavioral Research Center Group." Ann Neurol 42(5): 679-88.
- Gisslen, M., et al. (1999). "Cerebrospinal fluid viral load, intrathecal immunoactivation, and cerebrospinal fluid monocytic cell count in HIV-1 infection." J Acquir Immune Defic Syndr 21(4): 271-6.
- McArthur, J. C., et al. (1997). "Relationship between human immunodeficiency virus-associated dementia and viral load in cerebrospinal fluid and brain." Ann Neurol 42(5): 689-98.
- Eggers, C. C., et al. (1999). "HIV infection of the central nervous system is characterized by rapid turnover of viral RNA in cerebrospinal fluid." J Acquir Immune Defic Syndr Hum Retrovirol 20(3): 259-64.
- Bacellar, H., et al. (1994). "Temporal trends in the incidence of HIV-1-related neurologic diseases: Multicenter AIDS Cohort Study, 1985-1992." Neurology 44(10): 1892-900.
- Hengge, U. R., et al. (1998). "HIV-1 RNA levels in cerebrospinal fluid and plasma correlate with AIDS dementia." Aids 12(7): 818-20.
- Brew, B. J., et al. (1997). "Levels of human immunodeficiency virus type 1 RNA in cerebrospinal fluid correlate with AIDS dementia stage." J Infect Dis 175(4): 963-6.
- Cinque, P., et al. (1998). "Elevated cerebrospinal fluid levels of monocyte chemotactic protein-1 correlate with HIV-1 encephalitis and local viral replication." Aids 12(11): 1327-32.
  Gisslen, M. and L. Hagberg (2001). "Antiretroviral treatment
- Gisslen, M. and L. Hagberg (2001). "Antiretroviral treatment of central nervous system HIV-1 infection: a review." HIV Med 2(2): 97-104.

- Foudraine, N. A., et al. (1998). "Cerebrospinal-fluid HIV-1 RNA and drug concentrations after treatment with lamivudine plus zidovudine or stavudine." Lancet 351(9115): 1547-51.
- 18. Gisslen, M., et al. (1997). "HIV-1 RNA is not detectable in the cerebrospinal fluid during antiretroviral combination therapy." Aids 11(9): 1194.
- Tozzi, V., et al. (1999). "Positive and sustained effects of highly active antiretroviral therapy on HIV-1-associated neurocognitive impairment." Aids 13(14): 1889-97.
- Cohen, R. A., et al. (2001). "Neurocognitive performance enhanced by highly active antiretroviral therapy in HIV-infected women." Aids 15(3): 341-5.
- 21. Deutsch, R., et al. (2001). "AIDS-associated mild neurocognitive impairment is delayed in the era of highly active antiretroviral therapy." Aids 15(14): 1898-9.
- Stankoff, B., et al. (2001). "Clinical and spectroscopic improvement in HIV-associated cognitive impairment." Neurology 56(1): 112-5.
- Sacktor, N., et al. (2002). "HIV-associated cognitive impairment before and after the advent of combination therapy." J Neurovirol 8(2): 136-42.
- 24. Kerza-Kwiatecki, A. P. and S. Amini (1999). "CNS as an HIV-1 reservoir; BBB and drug delivery." J Neurovirol 5(2): 113-4.
- 25. Price, R. W. and S. Staprans (1997). "Measuring the "viral load" in cerebrospinal fluid in human immunodeficiency virus infection: window into brain infection?" Ann Neurol 42(5): 675-8.
- Antinori, A., et al. (2002). "Factors influencing virological response to antiretroviral drugs in cerebrospinal fluid of advanced HIV-1-infected patients." Aids 16(14): 1867-76.
- Ammassari, A., et al. (2000). "AIDS-related focal brain lesions in the era of highly active antiretroviral therapy." Neurology 55(8): 1194-200.
- Langford, T. D., et al. (2002). "Severe, demyelinating leukoencephalopathy in AIDS patients on antiretroviral therapy." Aids 16(7): 1019-29.
- Cinque, P., et al. (1998). "Cerebrospinal fluid HIV-1 RNA levels: correlation with HIV encephalitis." Aids 12(4): 389-94.
- Staprans, S., et al. (1999). "Time course of cerebrospinal fluid responses to antiretroviral therapy: evidence for variable compartmentalization of infection." Aids 13(9): 1051-61.
- Bossi, P., et al. (1998). "The level of human immunodeficiency virus (HIV) type 1 RNA in cerebrospinal fluid as a marker of HIV encephalitis." Clin Infect Dis 26(5): 1072-3.
- 32. Garcia, F., et al. (1999). "Cerebrospinal fluid HIV-1 RNA levels in asymptomatic patients with early stage chronic HIV-1 infection: support for the hypothesis of local virus replication." Aids 13(12): 1491-6.
- Kravcik, S., et al. (1999). "Cerebrospinal fluid HIV RNA and drug levels with combination ritonavir and saquinavir." J Acquir Immune Defic Syndr 21(5): 371-5.
- Polis, M. A., et al. (2003). "Suppression of cerebrospinal fluid HIV burden in antiretroviral naive patients on a potent fourdrug antiretroviral regimen." Aids 17(8): 1167-72.
- 35. Powderly, W. G. (2000). "Current approaches to treatment for HIV-1 infection." J Neurovirol 6(Suppl 1): S8-S13.
- Wong, J. K., et al. (1997). "In vivo compartmentalization of human immunodeficiency virus: evidence from the examination of pol sequences from autopsy tissues." J Virol 71(3): 2059-71.
- Budka, H. (1991). "Neuropathology of human immunodeficiency virus infection." Brain Pathol 1(3): 163-75.
- Bell, J. E., et al. (1993). "Human immunodeficiency virus and the brain: investigation of virus load and neuropathologic changes in pre-AIDS subjects." J Infect Dis 168(4): 818-24.
- Koyanagi, Y., et al. (1987). "Dual infection of the central nervous system by AIDS viruses with distinct cellular tropisms." Science 236(4803): 819-22.
- Massari, F. E., et al. (1990). "In vivo T lymphocyte origin of macrophage-tropic strains of HIV. Role of monocytes during in vitro isolation and in vivo infection." J Immunol 144(12): 4628-32.
- 41. Liu, N. Q., et al. (2002). "Human immunodeficiency virus

type 1 enters brain microvascular endothelia by macropinocytosis dependent on lipid rafts and the mitogen-activated protein kinase signaling pathway." J Virol 76(13): 6689-700.42. Mayne, M., et al. (2000). "Release of calcium from inositol

- Mayne, M., et al. (2000). "Release of calcium from inositol 1,4,5-trisphosphate receptor-regulated stores by HIV-1 Tat regulates TNF-alpha production in human macrophages." J Immunol 164(12): 6538-42.
- Mayhan, W. G. (2002). "Cellular mechanisms by which tumor necrosis factor-alpha produces disruption of the blood-brain barrier." Brain Res 927(2): 144-52.
- 44. Liu, Y., et al. (2000). "Analysis of human immunodeficiency virus type 1 gp160 sequences from a patient with HIV dementia: evidence for monocyte trafficking into brain." J Neurovirol 6(Suppl 1): S70-81.
- Martin, C., et al. (1998). "Cerebrospinal fluid mononuclear cell counts influence CSF HIV-1 RNA levels." J Acquir Immune Defic Syndr Hum Retrovirol 17(3): 214-9.
- Georgsson, G. (1994). "Neuropathologic aspects of lentiviral infections." Ann N Y Acad Sci 724: 50-67.
- Romero, I. A., et al. (2000). "Interactions between brain endothelial cells and human T-cell leukemia virus type 1-infected lymphocytes: mechanisms of viral entry into the central nervous system." J Virol 74(13): 6021-30.
- 48. Chen, W.,et al. (2002). "Development of a human neuronal cell model for human immunodeficiency virus (HIV)-infected macrophage-induced neurotoxicity: apoptosis induced by HIV type 1 primary isolates and evidence for involvement of the Bcl-2/Bcl-xL-sensitive intrinsic apoptosis pathway." J Virol 76(18): 9407-19.
- Bragg, D. C., et al. (2002). "Infection of the choroid plexus by feline immunodeficiency virus." J Neurovirol 8(3): 211-24.
- Ellis, R. J., et al. (2000). "Cerebrospinal fluid HIV RNA originates from both local CNS and systemic sources." Neurology 54(4): 927-36.
- Shieh, J. T., et al. (1998). "Chemokine receptor utilization by human immunodeficiency virus type 1 isolates that replicate in microglia." J Virol 72(5): 4243-9.
- 52. He, J., et al. (1997). "CCR3 and CCR5 are co-receptors for HIV-1 infection of microglia." Nature 385(6617): 645-9.
- 53. Choe, H., et al. (1996). "The beta-chemokine receptors CCR3 and CCR5 facilitate infection by primary HIV-1 isolates." Cell 85(7): 1135-48.
- 54. Albright, A. V., et al. (1999). "Microglia express CCR5, CXCR4, and CCR3, but of these, CCR5 is the principal coreceptor for human immunodeficiency virus type 1 dementia isolates." J Virol 73(1): 205-13.
- 55. Bagasra, O., et al. (1996). "Cellular reservoirs of HIV-1 in the central nervous system of infected individuals: identification by the combination of in situ polymerase chain reaction and immunohistochemistry." Aids 10(6): 573-85.
- Gorry, P. R., et al. (2001). "Macrophage tropism of human immunodeficiency virus type 1 isolates from brain and lymphoid tissues predicts neurotropism independent of coreceptor specificity." J Virol 75(21): 10073-89.
  Wiley, C. A., et al. (1986). "Cellular localization of human im-
- Wiley, C. A., et al. (1986). "Cellular localization of human immunodeficiency virus infection within the brains of acquired immune deficiency syndrome patients." Proc Natl Acad Sci U S A 83(18): 7089-93.
- Chang, J., et al. (1998). "Unique HIV type 1 V3 region sequences derived from six different regions of brain: regionspecific evolution within host-determined quasispecies." AIDS Res Hum Retroviruses 14(1): 25-30.
- 59. Donaldson, Y. K.,et al. (1994). "In vivo distribution and cytopathology of variants of human immunodeficiency virus type 1 showing restricted sequence variability in the V3 loop." J Virol 68(9): 5991-6005.
- 60. Gartner, S., et al. (1997). "Gp120 sequence variation in brain and in T-lymphocyte human immunodeficiency virus type 1 primary isolates." J Hum Virol 1(1): 3-18.
- Hughes, E. S., et al. (1997). "Investigation of population diversity of human immunodeficiency virus type 1 in vivo by nucleotide sequencing and length polymorphism analysis of the V1/ V2 hypervariable region of env." J Gen Virol 78(Pt 11): 2871-82.

- 62. Korber, B. T., et al. (1994). "Genetic differences between blood- and brain-derived viral sequences from human immunodeficiency virus type 1-infected patients: evidence of conserved elements in the V3 region of the envelope protein of brain-derived sequences." J Virol 68(11): 7467-81.
- Shapshak, P., et al. (1999). "Independent evolution of HIV type 1 in different brain regions." AIDS Res Hum Retroviruses 15(9): 811-20.
- 64. van't Wout, A. B., et al. (1998). "Analysis of the temporal relationship between human immunodeficiency virus type 1 quasispecies in sequential blood samples and various organs obtained at autopsy." J Virol 72(1): 488-96.
- 65. Power, C., et al. (1995). "Distinct HIV-1 env sequences are associated with neurotropism and neurovirulence." Curr Top Microbiol Immunol 202: 89-104.
- 66. Jordan, C. A., et al. (1991). "Infection of brain microglial cells by human immunodeficiency virus type 1 is CD4 dependent." J Virol 65(2): 736-42.
- 67. Chan, S. Y., et al. (1999). "V3 recombinants indicate a central role for CCR5 as a coreceptor in tissue infection by human immunodeficiency virus type 1." J Virol 73(3): 2350-8.
- Strizki, J. M., et al. (1996). "Infection of primary human microglia and monocyte-derived macrophages with human immunodeficiency virus type 1 isolates: evidence of differential tropism." J Virol 70(11): 7654-62.
- 69. Lafeuillade, A., et al. (1996). "HIV-1 replication in the plasma and cerebrospinal fluid." Infection 24(5): 367-71.
- Morris, L., et al. (1998). "High human immunodeficiency virus type 1 RNA load in the cerebrospinal fluid from patients with lymphocytic meningitis." J Infect Dis 177(2): 473-6.
- Sei, S., et al. (1996). "Evaluation of human immunodeficiency virus (HIV) type 1 RNA levels in cerebrospinal fluid and viral resistance to zidovudine in children with HIV encephalopathy." J Infect Dis 174(6): 1200-6.
- 72. Gisslen, M., et al. (1998). "Cerebrospinal fluid viral load in HIV-1-infected patients without antiretroviral treatment: a longitudinal study." J Acquir Immune Defic Syndr Hum Retrovirol 17(4): 291-5.
- 73. Di Stefano, M., et al. (1998). "Neurological disorders during HIV-1 infection correlate with viral load in cerebrospinal fluid but not with virus phenotype." Aids 12(7): 737-43.
- 74. Lazarini, F., et al. (1997). "Human immunodeficiency virus type 1 DNA and RNA load in brains of demented and nondemented patients with acquired immunodeficiency syndrome." J Neurovirol 3(4): 299-303.
- Johnson, R. T., et al. (1996). "Quantitation of human immunodeficiency virus in brains of demented and nondemented patients with acquired immunodeficiency syndrome." Ann Neurol 39(3): 392-5.
- 76. Vazeux, R., et al. (1992). "Low levels of human immunodeficiency virus replication in the brain tissue of children with severe acquired immunodeficiency syndrome encephalopathy." Am J Pathol 140(1): 137-44.
- 77. Eggers, C., et al. (2000). "Rapid clearance of human immunodeficiency virus type 1 from ventricular cerebrospinal fluid during antiretroviral treatment." Ann Neurol 47(6): 816-9.
- Pialoux, G., et al. (1997). "Central nervous system as a sanctuary for HIV-1 infection despite treatment with zidovudine, lamivudine and indinavir." Aids 11(10): 1302-3.
- 79. Gisslen, M., et al. (1998). "Neurological efficacy of stavudine, zidovudine, and lamivudine." Lancet 352(9125): 402-3.
- 80. Gisslen, M., et al. (1998). "HIV-1 RNA detectable with ultrasensitive quantitative polymerase chain reaction in plasma but not in cerebrospinal fluid during combination treatment with zidovudine, lamivudine and indinavir." Aids 12(1): 114-6.
- McArthur, J. C., et al. (1999). "Human immunodeficiency virus-associated dementia." Semin Neurol 19(2): 129-50.
- Abdulle, S., et al. (2002). "Continuing intrathecal immunoactivation despite two years of effective antiretroviral therapy against HIV-1 infection." Aids 16(16): 2145-9.
- Brew, B. J., et al. (1996). "Predictive markers of AIDS dementia complex: CD4 cell count and cerebrospinal fluid concentrations of beta 2-microglobulin and neopterin." J Infect Dis 174(2): 294-8.

- Schrager, L. K. and M. P. D'Souza (1998). "Cellular and anatomical reservoirs of HIV-1 in patients receiving potent antiretroviral combination therapy." Jama 280(1): 67-71.
  Enting, R. H., et al. (1998). "Antiretroviral drugs and the
- Enting, R. H., et al. (1998). "Antiretroviral drugs and the central nervous system." Aids 12(15): 1941-55.
- McDowell, J. A., et al. (1999). "Pharmacokinetics of [(14)C]abacavir, a human immunodeficiency virus type 1 (HIV-1) reverse transcriptase inhibitor, administered in a single oral dose to HIV-1-infected adults: a mass balance study." Antimicrob Agents Chemother 43(12): 2855-61.
- Burger, D. M., et al. (1993). "Penetration of zidovudine into the cerebrospinal fluid of patients infected with HIV." Aids 7(12): 1581-7.
- Burger, D. M., et al. (1995). "Study on didanosine concentrations in cerebrospinal fluid. Implications for the treatment and prevention of AIDS dementia complex." Pharm World Sci 17(6): 218-21.
- Haworth, S. J., et al. (1998). "A single-dose study to assess the penetration of stavudine into human cerebrospinal fluid in adults." J Acquir Immune Defic Syndr Hum Retrovirol 17(3): 235-8.
- Tashima, K. T., et al. (1999). "Cerebrospinal fluid human immunodeficiency virus type 1 (HIV-1) suppression and efavirenz drug concentrations in HIV-1-infected patients receiving combination therapy." J Infect Dis 180(3): 862-4.
- Aweeka, F., et al. (1999). "Failure to detect nelfinavir in the cerebrospinal fluid of HIV-1--infected patients with and without AIDS dementia complex." J Acquir Immune Defic Syndr Hum Retrovirol 20(1): 39-43.
- Martin, C., et al. (1999). "Indinavir-based treatment of HIV-1 infected patients: efficacy in the central nervous system." Aids 13(10): 1227-32.
- Lanier, E. R., et al. (2001). "HIV-1 reverse transcriptase sequence in plasma and cerebrospinal fluid of patients with AIDS dementia complex treated with Abacavir." Aids 15(6): 747-51.
- 94. Venturi, G., et al. (2000). "Antiretroviral resistance mutations in human immunodeficiency virus type 1 reverse transcriptase and protease from paired cerebrospinal fluid and plasma samples." J Infect Dis 181(2): 740-5.
- Cunningham, P. H., et al. (2000). "Evidence for independent development of resistance to HIV-1 reverse transcriptase inhibitors in the cerebrospinal fluid." Aids 14(13): 1949-54.
- Bratanich, A. C., et al. (1998). "Brain-derived HIV-1 tat sequences from AIDS patients with dementia show increased molecular heterogeneity." J Neurovirol 4(4): 387-93.
- Adamson, D. C., et al. (1999). "Mechanisms and structural determinants of HIV-1 coat protein, gp41-induced neurotoxicity." J Neurosci 19(1): 64-71.
- Johnston, J. B., et al. (2001). "HIV-1 Tat neurotoxicity is prevented by matrix metalloproteinase inhibitors." Ann Neurol 49(2): 230-41.
- Kaul, M. and S. A. Lipton (1999). "Chemokines and activated macrophages in HIV gp120-induced neuronal apoptosis." Proc Natl Acad Sci U S A 96(14): 8212-6.
- 100. Barks, J. D., et al. (1997). "gp120, a human immunodeficiency virus-1 coat protein, augments excitotoxic hippocampal injury in perinatal rats." Neuroscience 76(2): 397-409.
- 101. Dreyer, E. B., et al. (1990). "HIV-1 coat protein neurotoxicity prevented by calcium channel antagonists." Science 248(4953): 364-7.
- 102. Kaiser, P. K., et al. (1990). "Neuronal injury due to HIV-1 envelope protein is blocked by anti-gp120 antibodies but not by anti-CD4 antibodies." Neurology 40(11): 1757-61.
- 103. Kanmogne, G. D., et al. (2002). "HIV-1 gp120 proteins and gp160 peptides are toxic to brain endothelial cells and neurons: possible pathway for HIV entry into the brain and HIV-associated dementia." J Neuropathol Exp Neurol 61(11): 992-1000.
- 104. Lannuzel, A., et al. (1997). "Human immunodeficiency virus type 1 and its coat protein gp120 induce apoptosis and activate JNK and ERK mitogen-activated protein kinases in human neurons." Ann Neurol 42(6): 847-56.

- 105. Giulian, D., et al. (1993). "The envelope glycoprotein of human immunodeficiency virus type 1 stimulates release of neurotoxins from monocytes." Proc Natl Acad Sci U S A 90(7): 2769-73.
- 106. Pattarini, R., et al. (1998). "The human immunodeficiency virus-1 envelope protein gp120 binds through its V3 sequence to the glycine site of N-methyl-D-aspartate receptors mediating noradrenaline release in the hippocampus." Neuroscience 87(1): 147-57.
- 107. Shrikant, P., et al. (1996). "HIV glycoprotein 120 enhances intercellular adhesion molecule-1 gene expression in glial cells. Involvement of Janus kinase/signal transducer and activator of transcription and protein kinase C signaling pathways." J Immunol 156(3): 1307-14.
- 108. Nath, A., et al. (1996). "Identification of a human immunodeficiency virus type 1 Tat epitope that is neuroexcitatory and neurotoxic." J Virol 70(3): 1475-80.
- 109. Prendergast, M. A., et al. (2002). "Neurotoxic effects of the human immunodeficiency virus type-1 transcription factor Tat require function of a polyamine sensitive-site on the Nmethyl-D-aspartate receptor." Brain Res 954(2): 300-7.
- 110. Conant, K., et al. (1998). "Induction of monocyte chemoattractant protein-1 in HIV-1 Tat-stimulated astrocytes and elevation in AIDS dementia." Proc Natl Acad Sci U S A 95(6): 3117-21.
- 111. Smith, D. G., et al. (2001). "Quinolinic acid is produced by macrophages stimulated by platelet activating factor, Nef and Tat." J Neurovirol 7(1): 56-60.
- 112. Gelbard, H. A., et al. (1994). "Platelet-activating factor: a candidate human immunodeficiency virus type 1-induced neurotoxin." J Virol 68(7): 4628-35.
- 113. Tyor, W. R., et al. (1992). "Cytokine expression in the brain during the acquired immunodeficiency syndrome." Ann Neurol 31(4): 349-60.
- 114. Sato-Matsumura, K. C., et al. (1998). "Development of HIV encephalitis in AIDS and TNF-alpha regulatory elements." J Neuroimmunol 91(1-2): 89-92.
- 115. Wesselingh, S. L., et al. (1993). "Intracerebral cytokine messenger RNA expression in acquired immunodeficiency syndrome dementia." Ann Neurol 33(6): 576-82.
- 116. Wilt, S. G., et al. (1995). "In vitro evidence for a dual role of tumor necrosis factor-alpha in human immunodeficiency virus type 1 encephalopathy." Ann Neurol 37(3): 381-94.
- 117. Westmoreland, S. V., et al. (1996). "Toxicity of TNF alpha and platelet activating factor for human NT2N neurons: a tissue culture model for human immunodeficiency virus dementia." J Neurovirol 2(2): 118-26.
- 118. Rhodes, R. H. (1993). "Histopathologic features in the central nervous system of 400 acquired immunodeficiency syndrome cases: implications of rates of occurrence." Hum Pathol 24(11): 1189-98.
- 119. Rostad, S. W., et al. (1987). "Human immunodeficiency virus (HIV) infection in brains with AIDS-related leukoencephalopathy." AIDS Res Hum Retroviruses 3(4): 363-73.
- 120. Luer, W., et al. (1994). "Acute diffuse leukoencephalitis in HIV-1 infection." J Neurol Neurosurg Psychiatry 57(1): 105-7.
- 121. Anders, K. H., et al. (1993). "Multifocal necrotizing leukoencephalopathy with pontine predilection in immunosuppressed patients: a clinicopathologic review of 16 cases." Hum Pathol 24(8): 897-904.

Received: January 14, 2005 / Accepted: May 30, 2005

Address for correspondence: Michael Baeuerle Department of Internal Medicine III University of Erlangen-Nuremberg Krankenhausstr. 12 D-91054 Erlangen, Germany Phone: +49 (0) 9131 8534742 Fax: +49 (0) 9131 8536448 E-mail: michael.baeuerle@med3.imed.uni-erlangen.de